

♂ 50 y.o.

## Present history

- Tunisian consulted for lower leg ulcer since 3 months



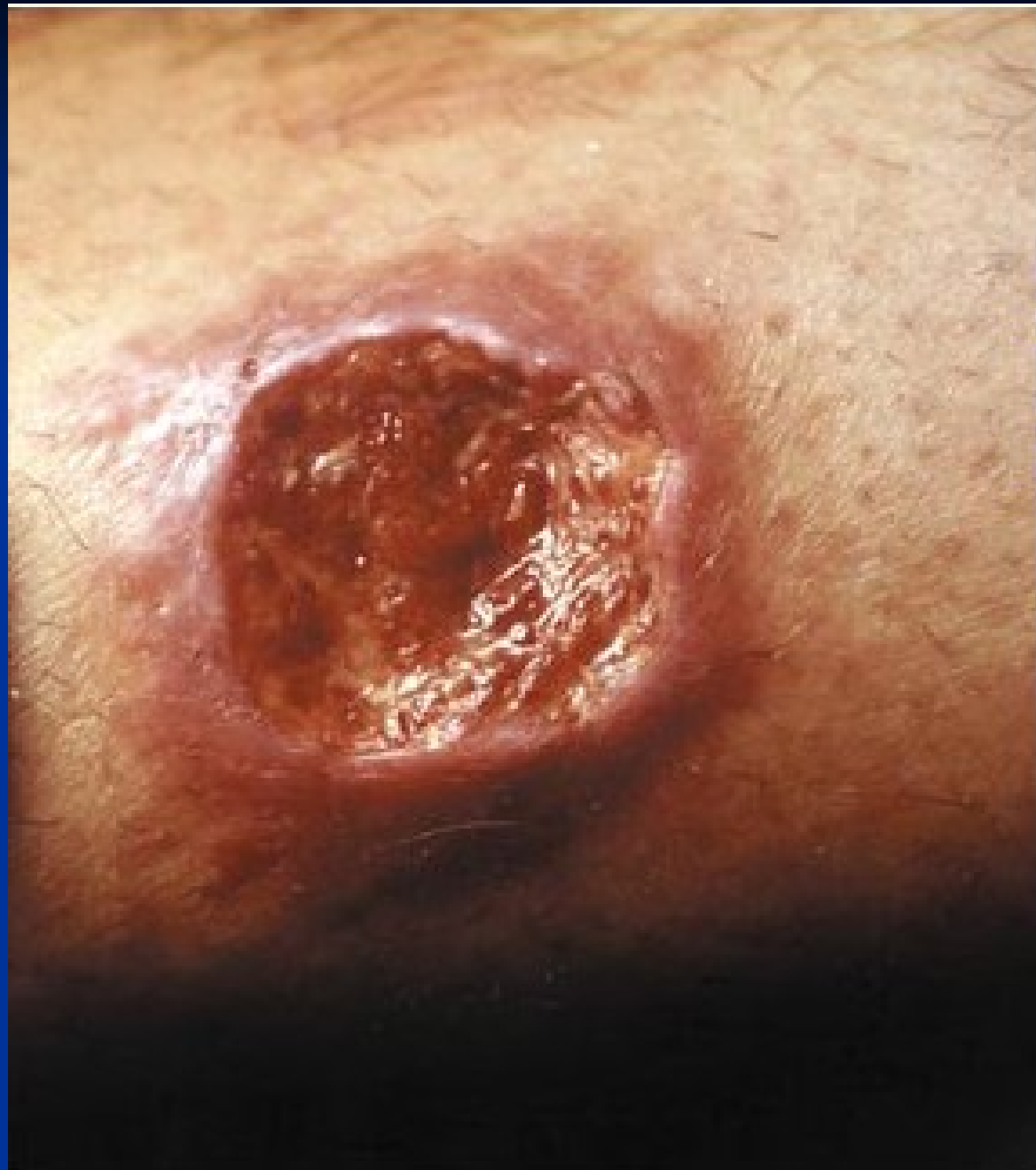

# Diagnostic?

## Leishmaniose